



PATIENT PRESENTING CLINICAL SIGNS

PATIENT Bailey Merriman History: Chronic vomiting, weight loss.

SPECIES Physical Examination: N/A.

Feline Urinalysis: N/A.

CBC: N/A.

BREED Serum Biochemistry: N/A.

DSH Radiographic Findings: N/A.

SEX

FS

Age

11 years

ULTRASONOGRAPHIC EXAMINATION OF THE ABDOMEN

Urinary System

Full urinary bladder with a normal thickness and appearance of the wall. Normal anechoic urine with no sediment or uroliths evident.

WEIGHT Normal trigone area, proximal urethra (0.2 cm), and iliac blood vessels.

Normal iliac lymph nodes. Ureters not visualized.

INTERPRETED BY

Remo Lobetti, BVSc,
MMedVet (Med), PhD, Dipl.
ECVIM

Normal renal size (left 3.5 cm, right 3.7 cm), echogenic appearance, cortico-medullary differentiation, pelvis, and capsule.

Reproductive System

N/A.

IMAGING PERFORMED BY

Sonya Myers, DVM

Adrenal Glands

Normal shape, echogenic appearance, position, and size. Left 0.34 cm, right 0.35 cm.

HOSPITAL NAME

Oviedo Veterinary Care and
Emergency

Spleen

Normal size (0.7 cm) and echogenic appearance. Smooth homogenous parenchyma, regular curvilinear capsule, and normal vasculature. No evidence of inflammatory, neoplastic, infarction, or infiltrative changes noted.

REFERRING VET

Dr McIntosh

Liver

Normal size, echogenic appearance, portal markings, and regular curvilinear capsule. No nodules or masses evident. Small gall bladder containing normal anechoic bile. Normal thickness and echogenic appearance of the gall bladder wall. Normal bile duct (0.1 cm).

INVOICE

303417

Gastrointestinal

DATE

9/20/22

Normal appearance of the stomach, duodenum, small intestine, ileo-cecal junction, and colon with no loss of layering, normal wall thickness (duodenum 0.16 cm, jejunum 0.22 cm) and peristaltic activity, and no distension of the lumen.



PATIENT *Pancreas*

Bailey Merriman

Enlarged (1.3 cm) with a diffuse hypoechogenic appearance and irregular capsule. Hyperechogenic appearance of the mesentery and fat surrounding the pancreas.

SPECIES *Free Abdomen*

Feline

Mesenteric lymphadenomegaly (0.5 x 1.2 cm) with normal shape and echogenic appearance. No ascites.

BREED

DSH

ULTRASONOGRAPHIC FINDINGS

SEX

Primary Findings:

FS

- Pancreatitis.
- Mesenteric lymphadenomegaly.

Age

11 years

Secondary Findings:

- None.

WEIGHT

INTERPRETATION OF THE FINDINGS & FURTHER RECOMMENDATIONS

INTERPRETED BY

The appearance of the pancreas is consistent with pancreatitis.

Remo Lobetti, BVSc,
MMedVet (Med), PhD, Dipl.
ECVIM

The most likely etiology for the lymph nodes would be reactive with lymphadenitis a differential diagnosis and infiltrative neoplasia an unlikely differential diagnosis.

Further assessment would be fPL/PSL assay.

IMAGING PERFORMED BY

Sonya Myers, DVM

Management would be fluid therapy as needed, low-fat intestinal diet, anti-emetics, and analgesics.

HOSPITAL NAME

Oviedo Veterinary Care and
Emergency

REFERRING VET

Dr McIntosh

INVOICE

303417

DATE

9/20/22



PATIENT

Bailey Merriman

IMAGES

Pancreas

SPECIES

Feline

BREED

DSH

SEX

FS

Age

11 years

WEIGHT

INTERPRETED BY

Remo Lobetti, BVSc,
 MMedVet (Med), PhD, Dipl.
 ECVIM

IMAGING PERFORMED BY

Sonya Myers, DVM

HOSPITAL NAME

Oviedo Veterinary Care and
 Emergency

REFERRING VET

Dr McIntosh

INVOICE

303417

DATE

9/20/22





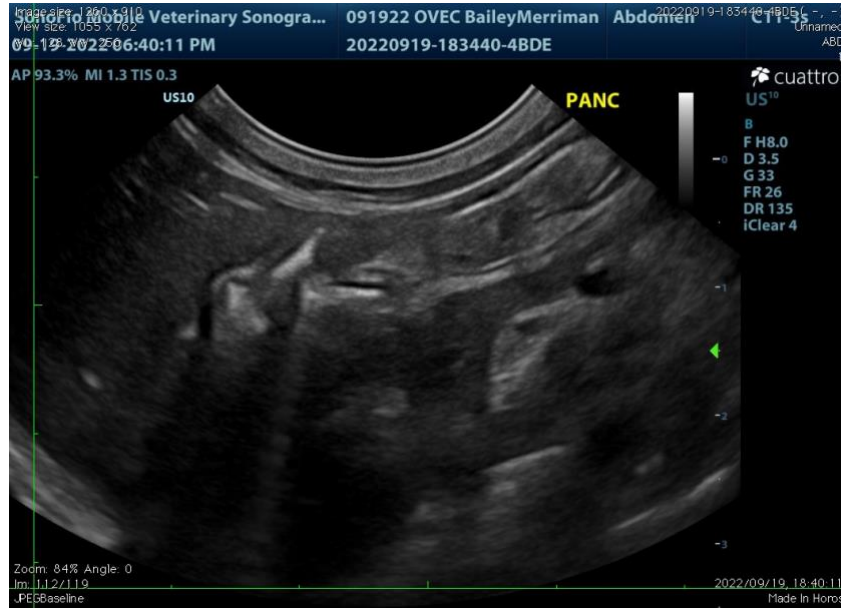

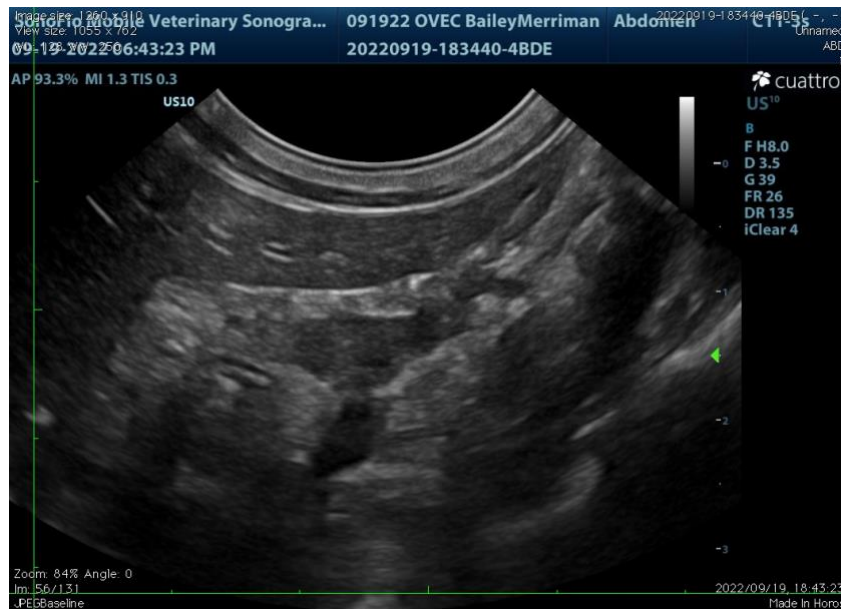

PATIENT Mesenteric lymph node

Bailey Merriman

SPECIES

Feline

BREED

DSH

SEX

FS

Age

11 years

WEIGHT



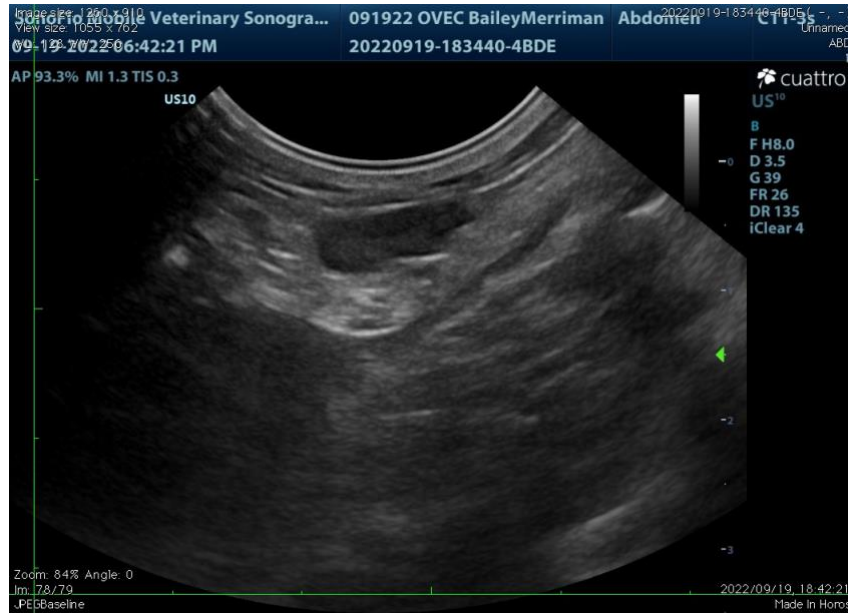

INTERPRETED BY

Remo Lobetti, BVSc,
 MMedVet (Med), PhD, Dipl.
 ECVIM

The information and recommendations provided are based on the images presented by the referring veterinarian. No evaluation can be communicated regarding pathology that was not visible in the image/video clips provided.

Thank you for this referral. If the clinical or image interpretation does not parallel your findings or if I can be of any further assistance, please contact me.

IMAGING PERFORMED BY

Sonya Myers, DVM

Remo Lobetti, BVSc, MMedVet (Med), PhD, Dipl. ECVIM (Internal Medicine)
rlobetti@mweb.co.za

HOSPITAL NAME

Oviedo Veterinary Care and
 Emergency

REFERRING VET

Dr McIntosh

INVOICE

303417

DATE

9/20/22